Nonstress Test and Umbilical Artery Doppler Examinations in the Assessment of Fetal Prognosis

FETAL PROGNOZU DEĞERLENDİRMEDE NONSTRESS TEST VE UMBİÜKAL ARTER DOPPLER İNCELEMELERİ

Gülcirı DİLMEN*, Mete F. TOPPARE*, Muazzez ÖZTÜRK*, Nilgün Öztürk Turhan*, Sedat IŞIK**

* Turkish Health and Therapy Foundation, Medical Center Hospital, Ankara TÜRKİYE

** Gazi University Medical Faculty, Ankara, TÜRKİYE

SUMMARY

- **Objective:** The value of color Doppler ultrasonography and fetal heart tracings for early diagnosis of fetal distress were evaluated in pregnant women.
- Institution: The study was carried on in Turkish Health and Therapy Foundation Medical Center Hospital, Departments of Radiology, pediatrics and Gynecology and Obstetrics, ANKARA
- Material and Method: 121 pregnant women between 24th and 42nd weeks of gestation were evaluated with color Doppler velocimetry and fetal heart tracing (Nonstress test-NST). The cases with normal and abnormal results of these test were prospectively reevaluated at birth by pediatricians. Sensitivity, specificity, (+) and (-) predictive values of these tests were calculated.
- Findings: 15 mothers had pathological indices in Doppler examination and ten cases turned out to have adverse fetal prognosis. Fourty mothers had abnormal NST test and 14 subsequently proved to have poor fetal prognosis. Only two cases with pathological results of both tests had favourable fetal prognosis. The sensitivity, specificity, (+) and (-) predictive values of Doppler indices were 40%, 95%, 57% and 90.4% respectively. These values for nonstress test were 58.8%, 80.8%, 30.3% and 93.3% respectively. The combination of these tests yielded higher values which were 54.4%, 97.7%, 75%, 94.6% respectively.
- **Conclusion:** The two tests compliment each other. Doppler velocimetry may be a good alternative method in the prenatal evaluation of fetal well-being and the two techniques should be concurrently used rather than making a preference.
- Key Words: Doppler Ultrasonography, Fetal Prognosis, Nonstress Test

T Klin J Gynecol Obst 1995, 5: 89-92

Ultrasonography Is a valuable method for the follow up of fetal growth and development. However It

Geliş Tarihi: 09.11.94

Yazışma Adresi: GülcinDilmen Çiftlik Cad. No: 57 Emek 06510 Ankara - TÜRKİYE

7 Klin J Gynecol Obst 1995, 5

ÖZET:

- **Amaç:** Gebe kadınlarda renkli Doppler ultrasonograms'! ile fetal kalp hızı monitorizasyonu (nonstres test) fetal distreste erken tan isal değerlerinin araştırılması.
- Çalışmanın Yapıldığı Yer: Türkiye Sağlık ve Tedavi Vakfı Tıp Merkezi Hastanesi, Radyoloji, Pediatri ve Kadın Hastalıkları ve Doğum Departmanları.
- Materyal ve Metod: Gebelik haftaları 24-42 haftalar arasında olan 121 gebe kadın renkli Doppler ultrasonografi ve fetal kalp hızı izlemi ile incelendi. Bu testlerin normal ve anormal sonuçları doğumda pediatristler tarafından prospektif olarak tekrar gözden geçirildi. Doppler ultrasonografi ve nonstres testi sensitivite, spesifisite, (+) ve (-) prediktif değerleri hesaplandı.
- Bulgular: Doppler ultrasonogram incelemede 15 annede patolojik indeksler saptandı. 10 vakada kötü fetal prognoz tesbit edildi. NST incelenmesinde 40 annede anormal trase saptandı; 14 vakada kötü fetal prognoz gözlendi. Her iki testten de patolojik sonuç alınan vakada fetal prognoz iyi olarak tesbit edildi. Doppler indeksi için sensitivite, spesifisite, (+) ve (-) prediktif değerler sırasylha %40, %95, %57, ve 90.4 bulundu. NST için bu değerler %58.8, %80.8, %30.3, ve %93.3 idi. Bu iki testin kombinasyonu olarak ise %54.4, %97.7, %75ve %94.6 ile daha yüksek değerlere ulaşılıyordu.
- Sonuç: Bu iki testin birbirini tamamladığı Doppler velosimetrinin fetüsün iyilik halinin belirlenebilmesi için prenatal değerlendirmede alternatif metod olduğu ve bu iki tekniğin arasında tercih yapılmasından ziyade birarada kullanılmasının uygun olacağı sonucuna varıldı.

Anahtar Kelimeler: Doppler Ultrasonography, Fetal Prognosis, Nonstress Test

T Klin Jinekol Obst 1995, 5: 89-92

has controversial value in the diagnosis of fetal distress. Several randomized investigations on the potential usefulness of umblical artery Doppler velocimetry in the prediction of fetal jeopardy have been reported. Studies by Cameron et al (1) and Trudinger and colleagues (2) have Indicated that the umbilical artery flow velocity wave form may be more sensitive than electronic fetal heart rate monitoring for detection of fetal distress during late pregnancy, and that flow veloci-

DİLMEN ve Ark.

NONSTRESS TEST AND UMBILICAL ARTERY DOPPLER EXAMINATIONS IN THE ASSESSMENT OF FETAL PROGNOSIS

ty wave form changes commonly precede fetal heart rate changes. Tyrell and associates (3) randomized 250 pregnancies and concluded that neonatal outcome was Improved when Doppler velocimetry was used. On the other hand, Newnham et ai (4) and Hofmeys and coworkers (5) were unable to demonstrate benefits for Doppler velocimetry in the management of a combined total of over 1400 complicated pregnancies.

Therefore the aim of this study was to assess the value of color Doppler ultrasonography for early diagnosis of fetal distress and to establish the relationship between the nonstress test (NST) and umblical artery blood flow velocity.

MATERIAL AND METHOD

Pregnant women with prenatal ultrasonographic measurements for predicting gestational age (biparietai diameter, femur length, abdominal circumference) that were in accordance to the last menstrual date were evaluated in the study. Doppler ultrasound of the umbilical artery flow waveform was studied prospectively as an admission test in 121 pregnant women between the 24th to 42nd gestational weeks, after conventional ultrasonography. Except the criteria of appropriate fetal growth for gestational age, the subjects were all selected randomly and women that gave birth in the following 72 hours (last antepartum) were included in the study. Informed consent was obtained from all the cases. A systolodiastolic index of 3.0 or more were classified as abnormal in color doppler ultrasonography (6-8). The results of the pregnant women with and without pathological patterns were prospectively evaluated. Babies with congenital anomalies were excluded. The results of antepartum fetal heart rate tracings were evaluated by obstetricians according to the criteria of FIGO subcommittee classification of fetal heart rate pattern (9): The FIGO subcomittee proposed the useful classification of fetal heart rate tracing as (a) normal (b) suspicious and (c) pathological

Normal pattern:

1. Baseline rate 110-150 bpm.

2. Amplitude of baseline variability 5-25 bpm.

3. Absence of decelerations except for sporadic, mild decelerations of very short duration.

4. Presence of two or more accelerations during a 10 minute period.

Suspicious pattern: Any of the following.

1. Baseline rate 150-170 bpm or 110-100 bpm

2. Amplitude of variability between 5-10 bpm for more than 40 minutes

3. Increased variability above 25 bpm.

4. Absence of accelerations for more than 40 minutes $% \left({{{\rm{T}}_{{\rm{T}}}}} \right)$

5. Sporadic decelerations of any type unless severe

Pathological pattern: Any of the following,

1. Baseline heart rate below 100 bpm or above 170 bpm.

2. Variability less than 5 bpm for more than 40 minutes.

3. Periodically recurring and repeated decelerations of any type

4. Sporadic and non recurrent severe variable, prolonged or late decelerations

5. A sinusoidal pattern: frequency 6 cycles/min; amplitude 10 bpm, duration 20 minutes

Normal implies that the trace assures fetal health. Pathological warrants some action in the form of additional tests or delivery on the clinical picture. The women with suspicious results of NST were excluded from the study. The women with pathological NST had all cesarean section.

All the neonates were examined by pediatricians immediately after delivery and the following criteria were regarded as adverse fetal prognosis:

- 1. The small for gestational age babies
- 2. Five minute Apgar score under 7
- 3. Meconium under vocal cords
- 4. Admittance to neonatal intensive care unit
- 5. Neonatal death

No selection for high-risk pregnancies was not carried out, thus randomizing the results. An aloka 680 SSD ultrasonography and 3.5 MHz probe was used.

RESULTS

The mean age of the pregnant women was 26.33 ± 5.45 years, mean gestational period was 39.76 ± 1.87 weeks. The mean birtweight of the babies

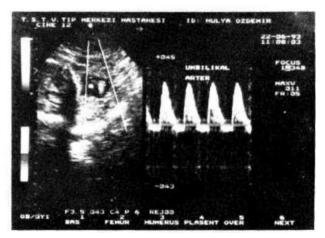

Figure 1. Reversed end diastolic umblical artery flow in color Doppler velocimetry. Şekil 1. Renkli doppler velosimetride ters dönmüş enddiostalik umblikal arter akımı

TKlin Jinekol Obst 1995, 5

DILMEN VE ARK. NONSTRESS TEST AND UMBILICAL ARTERY DOPPLER EXAMINATIONS IN THE ASSESSMENT OF FETAL PROGNOSIS

 Table 1. NST and doppler indices in assessing fetal prognosis

Tablo 1. Fetal prognozu değerlendirmede NST ve Doppler göstergeleri.

S	ensitivity %	Speficity %	(+)predictive value%	(-)predictive value%
Umbilical artery Doppler inde	40.0 9x	95.	0 57.0	90.4
Nonstress te (NST)	est 58.8	80.	8 30.3	93.3
NST+umblic artery Doppl		97.	7 75	94.06

of 121 women was 3383±509.21 gr. Seventy-three cases had spontaneous vaginal birth, the rest had cesarean section (25 cases for fetal distress and 23 cases electively-repeat C/S, aged primipara etc). Eleven babies were under 37 weeks of gestational age.

Two cases had pregnancy induced hypertension and negative end diastolic umbilical artery flow (Figure 1). One of these pregnancies resulted in fetal loss before intervention as the fetus was in the 24th week, the other pregnancy was terminated at 32 nd week by cesarean section and the baby was discharged uneventfully after three weeks of follow up in the neonatal intensive care unit.

Fifteen mothers had pathological indices in doppler examination and ten cases turned out to have adverse fetal prognosis. Among these ten mothers six had pathological nonstress test.

Fourty mothers had abnormal NST test in the study group and among these 14 turned out to have poor fetal prognosis. The sensitivity, sepcificity, positive and negative predictive values of umbilical artery doppler indices, NST and both of these tests are shown in Table I. We encountered only two cases with pathological results of both tests and good fetal prognosis. There were also five (one with menengocel, four with chronic meconium aspiration) cases with normal test results and poor fetal outcome. Altogether 19 cases had poor fetal prognosis. Abnormal doppler indices were recorded in 10 of them. The remaining 9 cases consisted of 1 case of menengocel, 4 cases of chronic meconium aspiration, and 5 cases of postdate fetuses.

DISCUSSION

The value of ultrasonography in the assessment of fetal growth and development is without debate. However even color doppler ultrasonography may prove inadequate in the demonstration of fetal distress due to meconium aspiration and surmaturation although it is useful in revealing fetal distress due to plasental insufficiency (10-12).

Ogunyemi et al found the sensitivity, specificity, positive and negative predictive value of umbilical S/C index to be 65%, 83%, 20% and 91% respectively (13). In many centers, NST patterns are taken as the criteria for predicting fetal distress. This results in the elevation of cesarean section rate due to false positive NST reports (14-16). Brar et al (17) claimed that in the discrimination of false positive late decelerations, umbilical artery doppler indices might be valuable. Malcus et al (11) showed that doppler indices are helpful ir the assessment of small for date fetuses in their series of 377 patients. They reported the sensitivity, specificity, negative and positive predictive value of dopp ler examination to be 0.39, 0.86, 0.95 and 0.16 res pectively. On the other hand NST was reported to have a sensitvity of 0.23, positive predictive value of 0.15 and negative predictive value of 0.97. The same study reported no significant correlation between dopp ler indices and the other parameters for assessing fetal prognosis (such as APGAR score and umbilical ar tery pH measurements). Jensen et al (18) reportec that doppler indices are related to redistribution of blood flow during fetal asphyxia, hence doppler exami nation could be of value only if the fetal distress is pri marily of placental origin. Doppler examination may prove inadequate in fetal distress due to other rea sons, e.g. acid base disturbances (19). The results o the present study is harmonious with the results o Malcus et al (11). The high sensitivity and specificity values of Ogunyemi et al (13) may in part be due to the selection of high risk pregnancies. In the norma population, assessment of fetal distress and decision for the method of birth by the doppler indices alone may not be appropriate (11). Therefore in the presen study the combination of these two techniques was used and apparently was more reliable than using a single technique, although it may of concern that the patient population was a heterogenous one and admit tance to the neonatal intensive care unit may be rela ted to high cesarean section rate.

As cost-effective investigation, doppler studies are helpful in detecting the poor prognosis babies and should not be regarded as a research tool although the relatively high initial cost of establishment and re quired expertise comprise the two major obstacles fo rapid dissemination of this technique. It is concluded that NST and doppler examinations are two valuable techniques in which a normal result often indicates a fetus without distress. The two techniques complimen each other and their combination result in a more re liable assessment.

KAYNAKLAR

 Cameron AD, Nicholson SF, Nimrod CA, Harder JR, Davie: DM. Doppler waveforms in the fetal aorta and umblical arte ry in patients with hypertension in pregnancy. Am J Obste Gynecol 1988, 158,339-45.

NONSTRESS TEST AND UMBILICAL ARTERY DOPPLER EXAMINATIONS IN THE ASSESSMENT OF FETAL PROGNOSIS

- Trudinger BJ, Cook Cm, Jones L, Giles WB. A comparison of fetal heart rate monitoring and umblical artery waveforms in the recognition of fetal compromise. Br J Obstet Gynaecol 1986,93:171-5.
- Tyrell SW, Lilford LJ, MacDonakj HN, Nelson EJ, Porter J, Grupta JK. Randomized comparison of routine vs highly selective use of Doppler ultrasound and biophysical scoring to investigate high risk pregnancies. Br J Obstet Gynecol 1990; 97:909.
- Newnham JP, O Dea MR, Reid KP, Diepeveen DA: Doppler bw velocimetry waveform analysis in high risk pregnancies: A randomized controlled trial. Br J Obstet Gynaecol 1991;98:956
- Hofmeyr GJ, Pattinson R, Buckley D, Jennings J, Redmon CWG. Umblical artery resistance index as a screening test for fetal well-being. II. Randomized feasibility study. Obstet Gynecol 1991, 78:359
- Fleischer A, Schulman H, Farmakides G, Bracero L, Blattner P, Randolph G: Umblical velocity wave forms in intrauterine growth retardation. Am J Obstet Gynecol 1985; 151:502.
- Rochelson B, Schulman H, Fleischer A, Farmaside G, Bracero L, Ducey J, Winter D, Penny B: The significance of doppler umblical artery velocymetry in the small for gestational age fetus. Am J Obstet Gynecol 1987; 156;1223-6.
- Dilmen G, Aytaç S, Toppare MF, Öztürk M, Gökşin E. Umblical artery blood flow characteristics in normal pregnancies. J. Obst Gyn Invest., 1994 38:96-99.
- 9. FIGO. Guidelines for the use of fetal monitoring. Int J Gyn Obstet. 1987: 25; 1159.
- Trundinger BJ, Giles WB, Cook CM, Bombardieri J, Collins L, Fetal umbilical artery flow velocity wave forms and placental resistance: Clinical significance. Br J Obstet Gynaecol 1985:92:23-30.

 Malcus P, Gudmunsson S, Marsal K, Kwok HH, vengadasalam D, Ratnat SS: Umbilical artery doppler velocymetry as a labor admission test. Obstetrics Gynecology. 1991; 77:10.

DiLMEN ve Ark

- Guidetti DA, Divom MY, Cavalieri RI_ Langer O, Merkatz IR, Fetal umblical artery flow velocymetry in postdate pregnancies. Am J Obstet Gynecol 1987;157;1521-3.
- Ogunyeml D, Stanley R, Lynch C, Fukushima T, Umbilical artery velocymetry in predicting perinatal outcome with intrapartum fetal distress. Obstet Gynecol 1992;80:377-80.
- 14. Parer JT, Livingstone EG: What is fetal distress? Am J Obstet Gynecol 1990;162;1421 -7.
- Sykes GS, Malloy PM, Johnson P, Stirrat GM, Turnbull AC, Fetal distress and the condition of the newborn infants. Br Med J 1983,287:943-5.
- Gilstrap LC.III, Hauth JC, Hankins GDV, Beck AW. Second stage fetal heart rate abnormalities and type of neonatal acidemia. Obstet Gynecol 1987;70:191-5.
- Brar S, Platt LD, Paul RH, Fetal umblical flow velocity waveforms using doppler ultrasonography in patients with late decelerations. Obstet Gynecol 1989;73:363-6.
- Jensen A, Hohmann M, Kunze! W, Dynamic changes in organ blood flow and oxygen concentration during acute asphyxia in fetal sheep. J Dev Physiol 1987;9:543-59.
- Yeomans ER, Gilstrap LC III, Levano KJ, Burns JS, Meconium in the amniotic fluid and fetal acid-base status Obstet Gynecol 1989;73:175-8.

92